

CSC FORM NO. 211 (1997)
MEDICAL CERTIFICATE
For Employment

PHILIPPINE CIVIL SERVICE

INSTRUCTIONS

1. This medical certificate should be accomplished by a government physician.
2. Attached this Certificate to original appointments and reinstatements.

FOR THE PROPOSED APPOINTEE

NAME (Last, First, Middle or if married woman, Maiden Name)			AGENCY
BELTRAN ABELARDO LAGANAS			PEO
ADDRESS			PROPOSED POSITION
170 BUENLAG BUGALLON PANGASINAN			SB Admin
AGE	SEX	CML STATUS	
50	M	MARRIED	

Pre-Employment Medical-Physical Tests

1. Blood Test
2. Urinalysis
3. Chest X-Ray
4. Drug Test
5. Neuro Psychiatric Examination (if necessary)

NOTE: ALL RESULTS OF EXAMINATIONS MUST BE ATTACHED TO THIS FORM

FOR THE PHYSICIAN

I hereby certify that I personally examined the abovenamed individual and found her/him to be physically and medically <u>fit</u> / <u>unfit</u> for employment.			
SIGNATURE OF PHYSICIAN   C. TERRADO, JR., M.D.		CERTIFICATE NUMBER #56665	OTHER INFOR THE APPOINTEE
OFFICIAL DESIGNATION MEDICAL CONSULTANT		HEIGHT (Bare feet) 5'6"	WEIGHT (Stripped) 167 lbs
AGENCY LINGAYEN DISTRICT HOSPITAL		DATE EXAMINED 3/15/16	



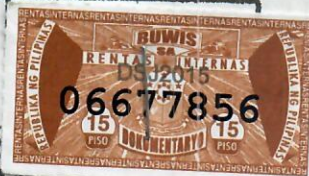

Republic of the Philippines
Province of Pangasinan
LINGAYEN DISTRICT HOSPITAL
2401 Lingayen Pangasinan

Name: Abelardo L. Beltran
Address/Ward: Buenlag, Bugallon/OPD
Physician: _____

Lab. Test No.: _____ Date: 3-11-16
Examination Requested: U/A
Sex: M Age: 50

MACROSCOPIC EXAMINATION

Color: yellow
Transparency: sl. turbid
pH/Reaction: 6.5
Specific Gravity: 1.015
Protein: negative
Sugar: negative

Pregnancy Test: _____

URINALYSIS

MICROSCOPIC EXAMINATION

Epithelial Cells: few
Pus Cells: 0-2/hpf
RBC: 0-2/hpf
Amorphous (): few
Bacteria: _____
Mucus Threads: _____
Casts: _____
Crystals: _____
Others: _____

GILDA M. MOLANO, RMT
Lic. No. 14300

Medical Technologist

SHELDON STEVEN C. AQUINO, MD, FPSP
Pathologist

Republic of the Philippines
Province of Pangasinan
LINGAYEN DISTRICT HOSPITAL
2401 Lingayen Pangasinan

Name: Abelardo L. Beltran Age: 50 Sex: M Ward: OPD Date: 3-11-16
Address: Buenlag, Bugallon Requesting Physician: _____

HEMATOLOGY

Hemoglobin: 139 g/l: M 140-170 g/L
F 120-150 g/L
WBC: 11.0 x 10/L
(N.V. -5-10 x 10/L)
RBC _____ x 10/L
M 4.6 - 6.2 x 10/L
F 4.2 - 5.4 x 10/L

Bleeding Time : _____ 1-3 mins.
Clotting Time : _____ 2-3 mins.
Hematocrit : 0.41 M: 40-50 vol%
F: 37-47 vol%
ESR : _____ M: 0-10 mm/hr
F: 0-20 mm/hr

FILM REPORTS:

a. Differential Count

Segmenters : 0.66 .50-.70
Lymphocytes : 0.30 .20-.40
Eosinophils : _____ .02-.04
Stabs : _____ .03-.05
Monocytes : 0.04 .02-.08
Juveniles : _____ .00-.01

Malaria Smear : _____
Thin : _____
Thick : _____
Blood Type : _____
- ABO : _____
- RH : _____
Platelet Count : _____
N.V. 150-400 x 10/L

GILDA M. NOLANO, RMT
Lic. No. 14300

Medical Technologist

SHELDON STEVEN C. AQUINO, MD, FPSP
Pathologist

TH970465
67

DEPARTMENT OF HEALTH
TRIPLE RJ DRUG TESTING LABORATORY
A. B. FERNANDEZ WEST, DAGUPAN CITY, PANGASINAN

Phone Number 092041880000

Report ID: DTO-R03

DRUG TEST REPORT

CCF No: 201603110004
Name: BELTRAN, ABELARDO LAGANAS
Birthdate: 08/04/1965 Age: 50 Gender: M

Transaction Date Time: 3/11/2016 10:38:00AM
Report Date Time: 3/11/2016 10:39:58AM

Test Method TEST KIT

Purpose
Government Employment

Requesting Parties
LOCAL EMPLOYMENT

Result

Drug/Metabolite	Result	Remarks
METHAMPHETAMINE	NEGATIVE	PASSED
TETRAHYDROCANNABINOL	NEGATIVE	PASSED

Test Conducted By

77 *CL Lopez*
CRISTITA SIAPNO LOPEZ

Analyst

Approved By

[Signature]
DR. MARK VINCENT R. MERCADO MD 87

Head of Laboratory

Valid Within 12 Month/s from Transaction Date

This is a DOH-DDB IDTOMIS generated report



URDUJA GENERAL HOSPITAL

Governor Antonio U. Sison St., Poblacion, Lingayen, Pangasinan
urdujagen@yahoo.com.ph
Tel. No.: (075) 542-29-46

DEPARTMENT OF RADIOLOGY

Name: BELTRAN, ABERARDO L.	Age: 50	Sex: MALE	Xray No. 2016-302
Address: BUGALLON, PANGASINAN	Requesting Physician: PER REQUEST	Date: MARCH 11, 2016	Station; OPD

XRAY REPORT

CHEST PA:

No active parenchymal infiltrates are noted.
The heart is normal in size.
Diaphragm, sulci and bony thorax are intact.

IMPRESSION:

NORMAL CHEST FINDINGS.

ZHENAH ZENY S. TOVERA, MD FPCR.
Radiologist